Origins & Insertions Quiz

The Right Clavicle

- (A) Sternocleidomastoid Muscle
- (B) Deltoid Muscle
- (C) Pectoralis Major Muscle
- (D) Sternohyoid Muscle
- (E) Trapezius Muscle
- (F) Subclavius Muscle



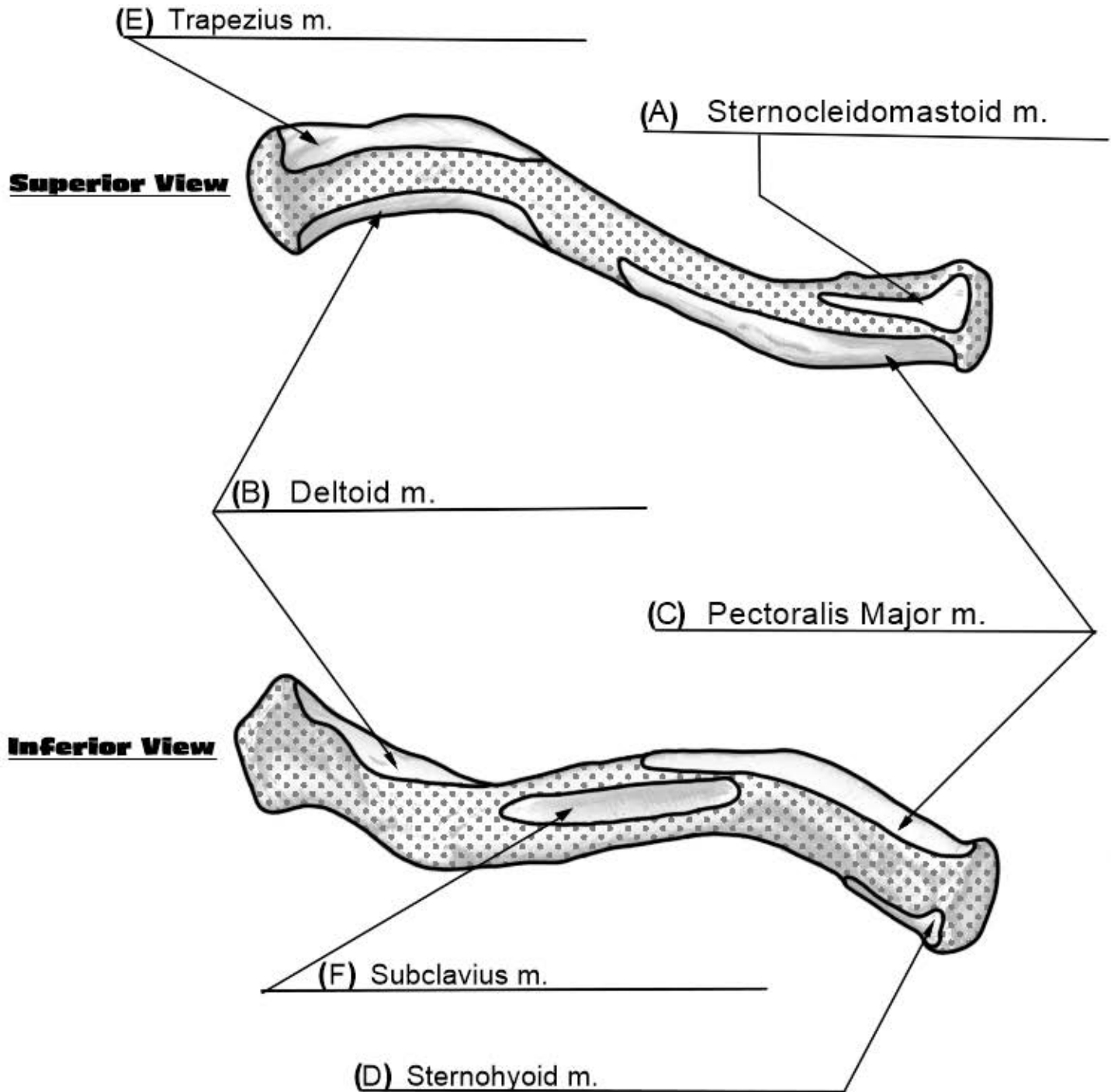

The Right Clavicle

- (A) Shaft
- (B) Sternal End
- (C) Acromial End

Superior View



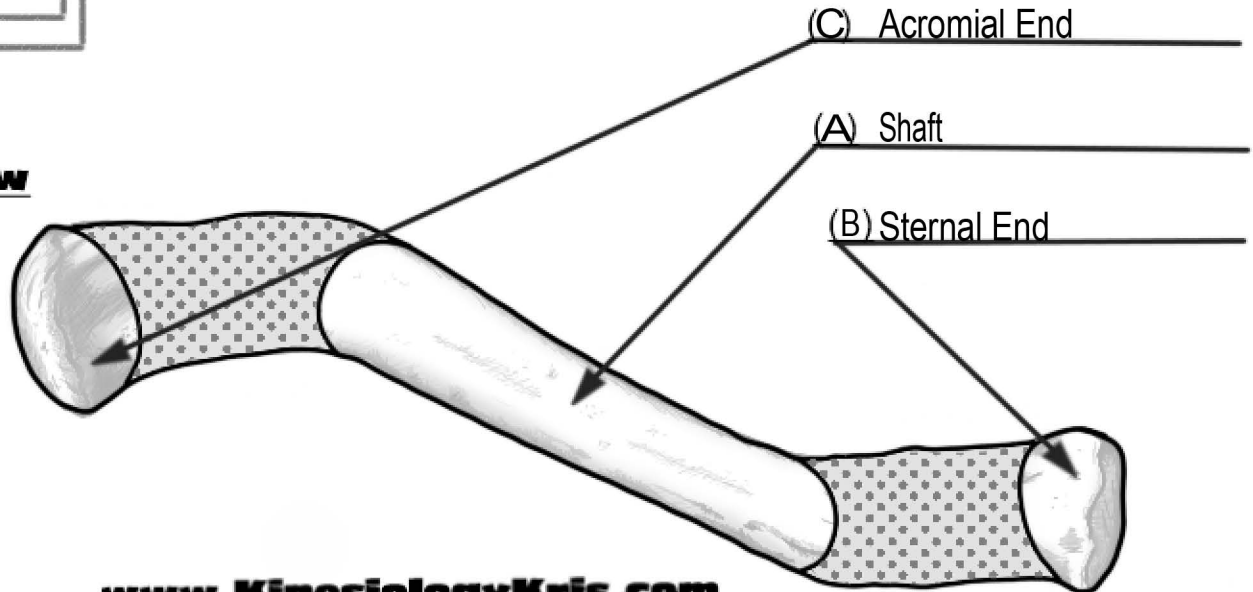

www.KinesiologyKris.com

Inferior View



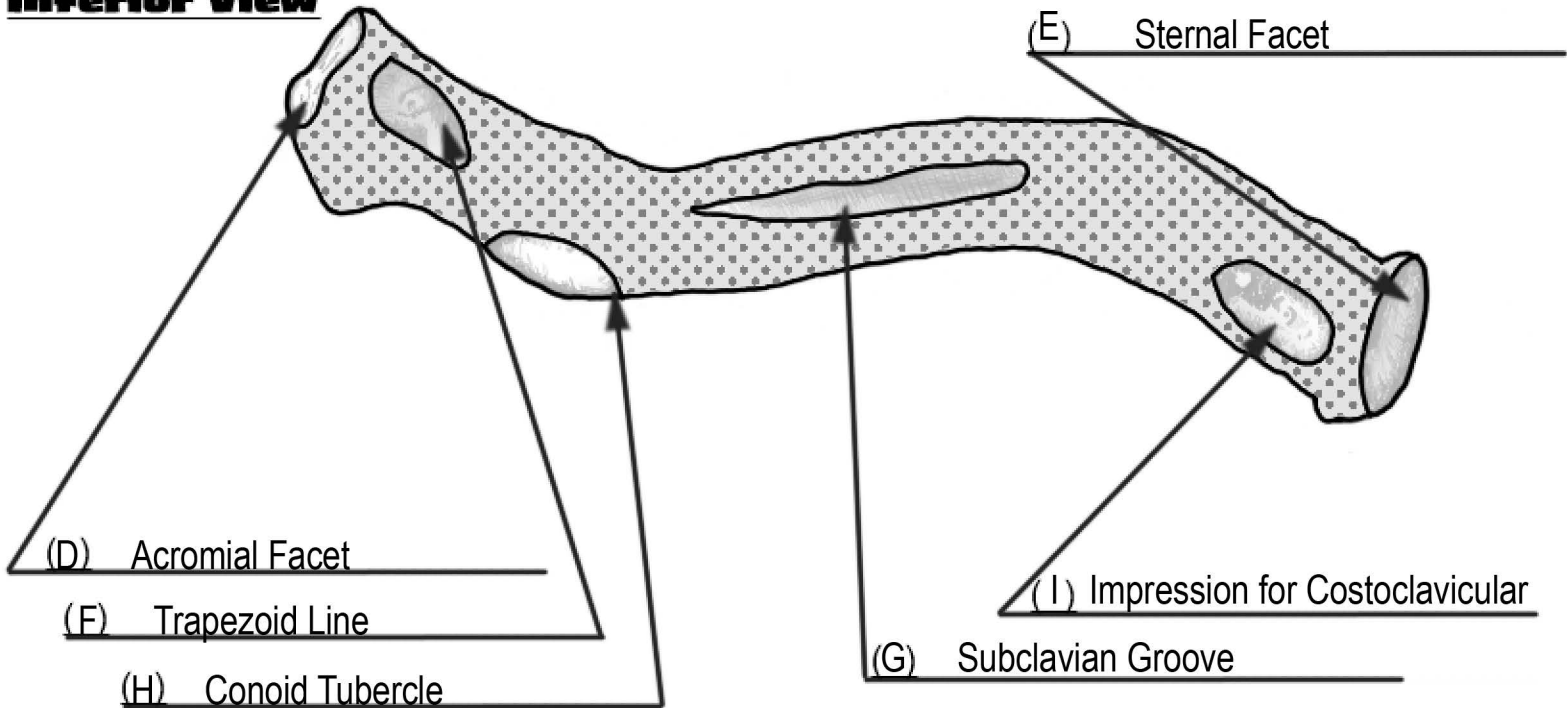

- | | |
|---------------------|---|
| (D) Acromial Facet | (E) Sternal Facet |
| (F) Trapezoid Line | (G) Subclavian Groove |
| (H) Conoid Tubercle | (I) Impression for Costoclavicular ligament |